

# An updated review of cribriform carcinomas with emphasis on histopathological diagnosis and prognostic significance

Giovanni Branca, Antonio Ieni, Valeria Barresi, Giovanni Tuccari, Rosario Alberto Caruso

Department of Human Pathology G. Barresi, University of Messina, Italy

## Abstract

Cribriform is a histopathological term used to describe a neoplastic epithelial proliferation in the form of large nests perforated by many quite rounded different-sized spaces. This growth pattern may be seen in carcinomas arising in different organs, and shows important prognostic implications. Therefore, recent data in literature suggest that cribriform carcinoma is a histologically and clinically distinctive type of tumour that should be separated from other similar tumour types. In this article, the pathology of cribriform adenocarcinoma of the prostate, lung, breast, stomach, colon, thyroid, and skin is discussed with particular reference to morphologic and immunohistochemical features, differential diagnosis, and clinical behaviour.

## Introduction

In histopathology practice, the term cribriform (from the ancient Latin *cribrum i.e.* sieve) refers to neoplasms showing an architectural pattern of growth made up of straight packed glands endowed with unequally distributed lumina, lacking interposed

stromal tissue (Figure 1).<sup>1</sup> A cribriform pattern has been identified in invasive neoplasms arising in different organs.<sup>2-7</sup> Recently, cribriform neoplasms have been reclassified as more aggressive entities than previously reported (*e.g.*, carcinoma of the lung, prostate, stomach, and colon).<sup>4,8-11</sup> Therefore, the identification of a cribriform pattern may have practical prognostic implications for pathologists and oncologists.<sup>1</sup> Our aim is to review morphological and immunohistochemical features, as well as discuss the differential diagnosis, and prognostic implications of this histologic type.

## Cribriform pattern in invasive prostate cancer

Several studies have demonstrated that a cribriform pattern in radical prostatectomy specimens was associated with extraprostatic extension, positive surgical margins, distant metastases, and cancer-specific mortality.<sup>7,12,13</sup> In 2005, the International Society of Urological Pathology (ISUP) assigned a Gleason grade 4 rather than Gleason grade 3 for a cribriform pattern.<sup>8,9</sup> In 2009, Lotan *et al* showed that there was often histologic continuity between glomeruloid glands and cribriform pattern.<sup>14</sup> Glomeruloid pattern is a term used to describe dilated glands containing intraluminal cribriform structures with a single point of attachment, reminiscent of a renal glomerulus.<sup>7,14</sup> Two recent studies suggest that glomeruloid structures could be considered as an early stage of cribriform Gleason pattern 4.<sup>14</sup> Moreover, Lotan *et al.* showed that 84% of cases with glomeruloid glands were associated with Gleason grade 4, or higher, cancer.<sup>14</sup> At the 2014 ISUP grading conference, assigned for glomeruloid pattern was assigned a Gleason grade 4.<sup>7</sup> Solid nests or cribriform structures with comedonecrosis are considered Gleason pattern 5.<sup>7</sup>

The differential diagnosis for atypical cribriform lesions of the prostate has become increasingly complex and includes intraductal carcinoma of the prostate (IDC-P), high-grade prostatic intraepithelial neoplasia (HG-PIN), ductal carcinoma, and acinar cell carcinoma with cribriform pattern.<sup>15,16</sup> Invasive acinar adenocarcinoma may closely mimic IDC-P when it has a cribriform or solid architecture. The key difference between IDC-P and invasive acinar adenocarcinoma with cribriform/glomeruloid pattern is a lack of any basal cell layer present in invasive acinar adenocarcinoma.<sup>7,15,17,18</sup> IDC-P must be distinguished from HG-PIN. Usually, in HG-PIN tumour cells are uniformly atypical with nuclear size 2-3 times normal adjacent nuclei, whereas in IDC-P there is a marked pleomorphism with nuclear size >6 times normal adjacent nuclei.<sup>15,17,19,20</sup> Moreover, HG-PIN involves few glands, whereas IDC-P frequently involves >6 glands.<sup>15</sup> Comedonecrosis and mitoses are rarely seen in HG-PIN, whereas they are easily identifiable in IDC-P.<sup>15,17-20</sup> Immunohistochemical staining for PTEN may be useful in difficult cases, as it remains positive in HG-PIN and is negative in IDC-P.<sup>15,18,20,21</sup> Table 1 summarizes the

Correspondence: Giovanni Branca, Department of Human Pathology Gaetano Barresi, AOU Polyclinic G. Martino, Pad. D, via Consolare Valeria, 98125 Messina, Italy.  
E-mail: giobranca81@gmail.com

Key words: Cribriform carcinoma; histopathology; immunohistochemistry; differential diagnosis; prognosis.

Contributions: GB designed the research, provided overall supervision, edited the manuscript; AI provided overall supervision; VB provided overall supervision; GT provided overall supervision; RAC designed the research, provided overall supervision, edited the manuscript, and performed histologic photographs.

Conflict of interest: the authors declare no potential conflict of interest.

Received for publication: 19 September 2016.

Revision received: 15 December 2016.

Accepted for publication: 6 February 2017.

This work is licensed under a Creative Commons Attribution NonCommercial 4.0 License (CC BY-NC 4.0).

©Copyright G. Branca *et al.*, 2017  
Licensee PAGEPress, Italy  
Oncology Reviews 2017; 11:317  
doi:10.4081/oncol.2017.317

morphologic and immunohistochemical features that are useful in the differential diagnosis between HG-PIN, IDC-P, ductal carcinoma and acinar cell carcinoma with cribriform architecture.

### Invasive cribriform carcinoma of the breast

Invasive cribriform carcinoma is a rare histological type of invasive breast cancer accounting for less than 4% of all breast cancers.<sup>3,22,23</sup> Histologically, it is characterized by angulated epithelial nests composed of mild to moderate atypical cells arranged in a sieve-like pattern, which are surrounded by a fibrosclerotic stroma.<sup>3</sup> Typically, neoplastic cells with apical snouts as well as lumina occupied by microcalcification and mucin-like substance can be recognized.<sup>3,24</sup> Immunohistochemically, cancerous nests are positive for cytokeratins, and strongly for estrogen, as well as for progesteron receptors, but myoepithelial markers such as p63 and smooth muscle actin are not expressed.<sup>24</sup> Breast invasive cribriform carcinoma is subdivided into three forms: the pure invasive type (whenever >90% of a cribriform pattern of the entire lesion), the invasive type (*i.e.*, cribriform pattern plus a component of tubular carcinoma <50%), and the mixed type (characterized by 10-49% of a carcinoma with histotype other than tubular).<sup>3</sup> Generally, this neoplasm has a better prognosis compared to invasive carcinoma of no special type (10-year overall survival results between 90% and 100%) even if the mixed type showed a worse prognosis between the two forms.<sup>3,24</sup> Pleomorphism is minimal or absent, and nuclear grade I is present in at least 90% of cells. Mitotic figures are unusual. According to biomolecular classification of breast neoplasms, invasive cribriform carcinoma is mainly of the luminal A-type (luminal B-type has also been described), since estrogen and progesteron receptors are positively immunexpressed in contrast to a negative hyperexpression/amplification for Her2 receptors.<sup>3,22,24</sup>

Table 2 shows the main differential diagnostic considerations on adenoid cystic carcinoma, neuroendocrine tumours, and cribriform ductal carcinoma *in situ* and invasive.<sup>3,23,25-27</sup>

### Cribriform pattern in lung adenocarcinoma

Histology-based 2015 World Health Organization (WHO) classification of lung tumours identifies five histotypes: *e.g.*, lepidic, acinar, papillary, micropapillary, and solid, whereas a cribriform pattern is considered a rare variant of the acinar adenocarcinoma.<sup>5,10</sup> Warth *et al* identified predominant and minor patterns of lepidic, acinar, micropapillary, solid and cribriform components in a series of 674 resected adenocarcinomas.<sup>28</sup> Only 28 cases (4.2%) were cribriform predominant, although a minor component was frequently observed (28.6% of all cases).<sup>28</sup> Moreover, a cribriform pattern must be distinguished by metastatic cribriform neoplasms of other sites, including breast, prostate, ovary, pancreas, uterus, colon, and thyroid. Histologically, primary cribriform adenocarci-



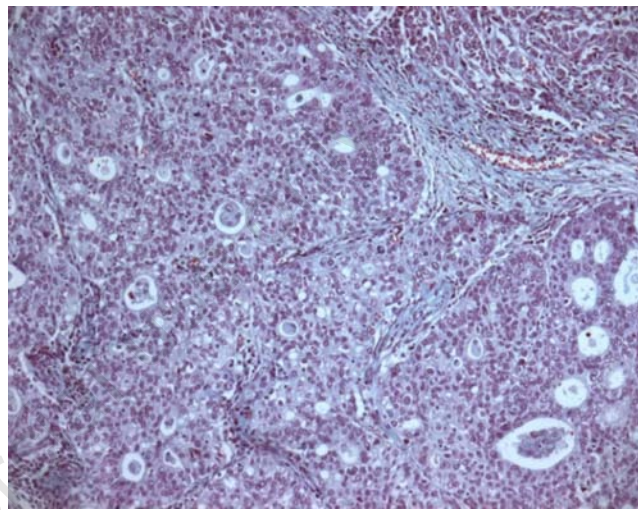

**Figure 1. Gastric carcinoma with a cribriform component. Note nests of epithelial cells with round spaces producing cribriform pattern (Hematoxylin and eosin staining; magnification, x100).**

**Table 1. Differential diagnosis among cribriform neoplasms of the prostate.**

HGPIN	IDC-P	Ductal carcinoma	Acinar carcinoma (cribriform pattern)	
Growth pattern or loose cribriform.	Usually micropapillary or Loose cribriform/micropapillary	Solid/dense cribriform slitlike spaces (endometrioid pattern)	Papillary, solid or cribriform with pattern (Gleason pattern 4)	Cribriform and glomeruloid
Comedonecrosis	No	Frequent non-focal	Present (invasive cribriform carcinoma)	Present in Gleason pattern 5
Basal cell layer	Intact or fragmented	At least partial	Absent	Absent
Gland size	Similar to adjacent normal glands	Expanded, branching	Large gland	Small glands
Cytological features	Cuboidal	Cuboidal cells	Tall columnar cells	Cuboidal cells
Nuclear features	2-3 times normal	>6 times normal	Elongated	Enlarged
Nucleoli	Prominent	Prominent	Prominent	Prominent
Mitoses	Rare	Few/frequent	Frequent	Frequent
Immunohistochemistry				
PSA	Positive	Positive	Positive	Positive
AMACR	Positive	Positive	Positive	Positive
PTEN	Positive	Negative in 61-84%	Negative	Data unavailable
Basal markers	Positive	Positive	Negative	Negative

nomas could show structures similar to: i) cribriform prostatic or breast adenocarcinomas, such as *roman bridges* and comedonecrosis; ii) mucinous adenocarcinomas of the pancreas or ovary such as garland-like distribution at the tumour periphery; iii) endometrioid adenocarcinomas such as subnuclear vacuoles and comedonecrosis; iv) colorectal adenocarcinomas such as dirty necrosis and scattered goblet cells; v) papillary thyroid carcinoma such as clearing of nuclear chromatin and overlapping of the nuclei.<sup>10</sup> However, a primary lung phenotype can be confirmed by immunohistochemistry (*i.e.*, TTF1+/CK7+/napsin A+) and negative results for other markers.<sup>5,10,29</sup>

The correlation between cribriform predominant pattern and ALK expression, EGFR or KRAS mutations is a controversial issue. Mackinnon was unable to find a specific molecular signature for cribriform predominant carcinomas, whereas Warth *et al.* showed high rates of KRAS and no EGFR mutations.<sup>10,28</sup> ALK-positive pulmonary adenocarcinomas were more frequently observed in tumours characterized by mixed growth pattern including acinar, solid, micropapillary, and cribriform.<sup>10,28,30</sup> Due to its rarity and controversy over classification, further studies are needed to verify specific associations of molecular signatures with a cribriform pattern. Recent studies suggest that cribriform pattern is associated with aggressive behavior.<sup>5,10</sup> Kadota *et al.* showed that cribriform predominant adenocarcinoma is characterized by a higher mitotic rate, vascular invasion, and tissue necrosis compared to acinar predominant adenocarcinoma.<sup>1</sup> In particular, Warth *et al.* showed that cribriform histotype heavily influences outcome, and propose that a cribriform pattern would be better included in high-grade tumours such as solid and micropapillary patterns rather than in the acinar group, as currently suggested by WHO classification.<sup>28</sup> Based on promising data demonstrating peculiar clinicopathologic features, several authors suggest the identification of a cribriform pattern as a specific histotype in future WHO lung tumours classifications.

### Cribriform-morular variant of papillary thyroid carcinoma

This name is referred to a rare variant of papillary thyroid carcinoma (corresponding to less than 0.5% of whole papillary thyroid carcinomas) that occurs sporadically, mainly in young women, or in association with FAP or Gardner syndrome, which, in the last WHO classification of endocrine tumours, is denominated simply *cribriform carcinoma*.<sup>6,31,32</sup> The prognosis as well as the biomolecular alterations (*i.e.*, presence of RET/PTC translocation, and no BRAF mutations) are similar to those discovered in classical papillary thyroid carcinoma.<sup>6</sup> Histological findings of this

tumour other than the cribriform pattern of growth are: cuboidal to columnar shaped cells, the observation of intratumoral squamoid islands called morules (although they are squamous in morphology, they are devoid of keratinization or of cellular bridges), the eosinophilic biotin-containing inclusion of some nuclei localized within the morules, hyperchromatic/pseudostratified nuclei, focal nuclei with hallmark of papillary carcinoma (*i.e.*, clearing, grooves, intranuclear cytoplasmic inclusions), absence or scarcity of colloid, lack of mitotic activity and necrosis, and encapsulated well circumscribed edges with or without capsular and/or vascular invasion.<sup>6,31-35</sup> Immunohistochemically, neoplastic follicular cells are stained with antibodies against thyroglobulin (although with variable results), as well as for CK19 and TTF-1.<sup>31-33,36</sup> Intriguingly, the morular cells express CA-19.9 and CD10, whilst they are immunonegative for epithelial membrane antigen, high molecular weight cytokeratins, and vimentin.<sup>32</sup> An aberrant nuclear expression for betacatenin evidences an alteration in APC/Wnt pathway.<sup>32</sup> The main differential diagnosis is between the tall and columnar cells variant of papillary thyroid carcinoma.<sup>32,33</sup> Tall cell variant shows neoplastic cells with heights at least three times more compared to their widths, mainly papillary pattern of growth, lack of cribriform as well as morular structures, diffuse nuclear alterations typical of classical papillary thyroid carcinoma, basally located nuclei, necrotic areas, mitotic activity, diffuse immunostaining for thyroglobulin, detection of BRAF mutation, major incidence in older men, and, aggressive behavior.<sup>6,31-33</sup>



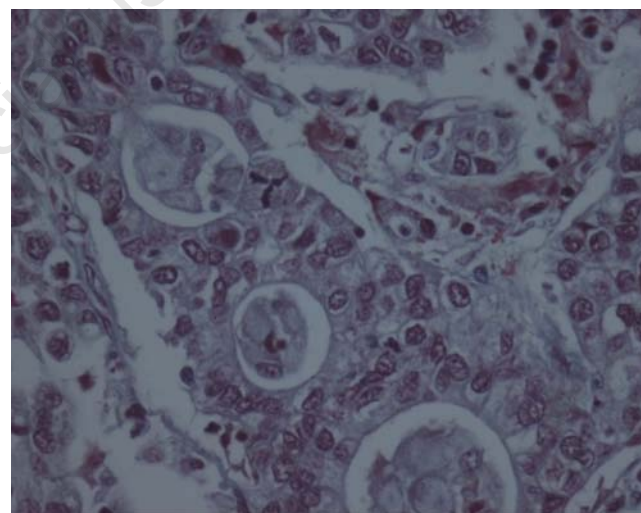

**Figure 2. Cribriform gastric carcinoma with tripolar mitosis (Hematoxylin and eosin staining; magnification, x400).**

**Table 2. Differential diagnosis of invasive cribriform carcinoma of the breast.**

Histological type	Microscopy	Immunohistochemistry
Adenoid cystic carcinoma	Round-shaped spaces containing dPAS positive basement membrane-like substance surrounded by two cell types (myoepithelial basaloid and eosinophilic cells) No ductal carcinoma <i>in situ</i>	cKit positive cells; p63, calponin, CK 5/6 positive myoepithelial cells Estrogen and progesterone receptors generally negative
Invasive neuroendocrine tumours	Nests/trabeculae of spindle, plasmacytoid or large clear cells	Synaptophysin and chromogranin positivity
Cribriform adenocarcinoma	Absence of dPAS positive cores Ductal carcinoma <i>in situ</i> may be present	No cKit positivity Myoepithelial cells absent on immunohistochemical stains Estrogen and progesterone receptors positive
Cribriform ductal carcinoma <i>in situ</i>	Presence of surrounding myoepithelial cells	P63, calponin, CK 5/6 positive myoepithelial cells

Instead, the columnar variant is typically characterized by supra and/or subnuclear vacuolization of pseudostratified hyperchromatic elongated cells, resembling those observed in early secretive stage of endometrial glands, which are well decorated by TTF1 antigen, but variably for thyroglobulin.<sup>6,31,32</sup> Moreover this variant of PTC is devoid of any cribriform-morular pattern, and shows an aggressive behavior.<sup>31,33,34</sup>

### Gastric carcinoma with cribriform component

A cribriform component in gastric adenocarcinoma morphologically similar to mammary intraductal carcinoma, is a rare pattern of growth recognized in this organ, which to date has been described only in a small cohort of intestinal type adenocarcinomas by Lino-Silva *et al.*<sup>4</sup> Moreover this histopathological pattern was not described in the last WHO Classification of Tumours of Gastrointestinal tract.<sup>37</sup> Gastric carcinoma with a cribriform component is mainly diagnosed in adult men in an age similar to that observed for common gastric adenocarcinoma, always associated with an intestinal type carcinoma component, and not correlated with histological hallmarks of *Helicobacter pylori* infection in the adjacent mucosa (*e.g.*, follicular gastritis, gastric atrophy, intestinal metaplasia).<sup>4</sup> Furthermore, gastric carcinoma with a cribriform pattern shows a major tendency to possess a higher stage, lymphovascular and perineural invasion, and a lower disease free survival rate, in comparison to conventional gastric carcinoma.<sup>4</sup> Figure 2 shows a gastric carcinoma with a cribriform component characterized by atypical mitosis (Figure 2). From an immunohistochemical viewpoint, tumour cells are diffusely decorated with CK7 and CK19, but focally for CK20.<sup>4</sup> Positivity for MUC5AC has also been described, whereas the estrogen and progesterone receptors, CDX2, MU1, MUC2, and GCDPF-15 are not expressed.<sup>4</sup> The most important differential diagnosis for gastric carcinoma with cribriform component is with a metastatic breast cribriform carcinoma.<sup>3,4</sup> However, the presence of an *in situ* adenocarcinoma component together with an immunonegative expression for the usual markers of breast carcinoma such as mammoglobin, progesterone and estrogen receptors, and GCDPF-15, are all useful elements for diagnosing primitive gastric adenocarcinoma with cribriform component.<sup>4</sup>

### Colonic cribriform comedo-type adenocarcinoma

This histotype has been briefly described in the current WHO Classification of Tumours of the Digestive System, and defined as an adenocarcinoma in which is recognized a cribriform pattern with a central area of comedo-like necrosis similar to that observed in mammary intraductal carcinoma.<sup>2</sup> Recently, a study by Lino-Silva *et al.* has highlighted a negative outcome for this entity.<sup>11</sup> Moreover, the majority of the cases enrolled in that study showed adverse prognostic findings such as high stage, lymphovascular invasion, lymph nodes metastasis in >5 of the harvested ones, and lower 5-year survival than conventional adenocarcinomas histotype.<sup>11</sup> Moreover, Kim *et al.* demonstrated a negative prognostic impact for those colorectal carcinomas with a cribriform component characterized by microsatellite instability high (MSI-H), in terms of shorter disease-free survival.<sup>38</sup>

### Primary cutaneous cribriform carcinoma

Cutaneous cribriform carcinoma, recently described in 1998, is

considered as a variant of sweat gland carcinoma, characterized by excellent outcome without recurrence and/or metastasis.<sup>39,40</sup> The main histopathological findings of this tumour are the following: i) partially or relatively well-circumscribed, non-encapsulated dermal nodule; ii) nests of epithelioid cells owning lumina; iii) pleomorphic elongated nuclei; iv) desmoplastic stroma; v) rare mitoses; vi) none lymphovascular or perineural invasion.<sup>39,40</sup> Immunohistochemical stains for CK5/6 and 7, CEA and EMA (luminal), C-kit (CD117) BerEp4, and S100 reveal positivity in tumour cells; CK20 invariably shows negativity.<sup>39</sup> Primary cutaneous cribriform carcinoma should be distinguished from primary cutaneous adenoid cystic carcinoma.<sup>39,40,41</sup> However, the latter histologic type is characterized by high recurrence risk, infiltrative growth pattern, rare lymph node and lung metastases, perineural infiltration.<sup>39,40,41</sup> Moreover, the tumour consists of basaloid cells surrounding hyaline, periodic acid-Schiff positive basement membrane-like substance or alcian blue (pH 2.5) positive mucins.<sup>41</sup> Immunohistochemistry is not helpful for the differential diagnosis against cribriform carcinoma.

### Conclusions

The diagnostic approach of pathologists in their daily practice is based on the analysis of architectural and cytological features, immunohistochemical stains and other ancillary techniques in the contest of knowledge of the clinical background of the case. Recently, cribriform pattern has emerged as a paradigmatic example of an additional adverse prognostic factor in adenocarcinomas of various organs, such as prostate, lung, stomach, colon. Instead, patients with breast cribriform carcinoma have significantly better survival rates than patients with invasive ductal cancer (not otherwise specified), whereas the prognosis of a cribriform-morular variant of papillary thyroid carcinoma is similar to that of classical papillary thyroid carcinoma. Thus, cribriform carcinoma is not only a morphologic tumour growth pattern, but also a prognostic factor. More research is required to evaluate the prognostic implications of a diagnosis of cribriform carcinoma in other organs such as in the skin. However, practicing pathologists should be aware that cribriform tumours of prostate, lung, stomach and colon are clinically aggressive, in order to diagnose and treat an affected patient correctly.

### References

- Kadota K, Yeh YC, Sima CS, et. al. The cribriform pattern identifies a subset of acinar predominant tumors with poor prognosis in patients with stage I lung adenocarcinoma: a conceptual proposal to classify cribriform predominant tumors as a distinct histologic subtype. *Mod Pathol* 2014;27:690-700.
- Hamilton SR, Bosman FT, Boffetta P, et al. Carcinoma of the colon and rectum. In: Bosman FT, Carneiro F, Hruban RH, Theise ND, eds. WHO Classification of Tumours of the Digestive System. Lyon: IARC; 2010. p 138.
- Rakha E, Pinder SE, Shin SJ, Tsuda H. Tubular carcinoma and cribriform carcinoma. In: Lakhani SR, Ellis LO, Schnitt SJ, Tan PH, van de Vijver MJ, eds. WHO Classification of Tumours of the Breast. Lyon: IARC; 2012. pp 44-5.
- Lino-Silva LS, Salcedo Hernández RA, Molina-Frías E. Mixed gastric carcinoma with intestinal and cribriform patterns: a distinctive pathologic appearance associated with poor prognosis in advanced stages and a potential mimicker of metastatic

- breast carcinoma. *Int J Surg Pathol* 2013;2:6-14.
5. Travis WD, Noguchi M, Yatabe Y, et al. Adenocarcinoma. In: Travis WD, Brambilla E, Burke AP, Marx A, Nicholson AG, eds. WHO Classification of tumours of the lung, pleura, thymus and Heart. Lyon: IARC; 2015. pp 26-37.
  6. Sak SD. Variants of papillary thyroid carcinoma: multiple faces of a familiar tumor. *Turk Patoloji Derg* 2015;31:34-47.
  7. Humphrey PA, Amin MB, Berney DM, et al. Acinar adenocarcinoma. In: Moch H, Humphrey PA, Ulbright TM, Reuter VE, eds. WHO Classification of Tumours of the Urinary System and Male Genital Organs. Lyon: IARC; 2016. pp138-62.
  8. Kir G, Sarbay BC, Gümü E, Topal CS. The association of the cribriform pattern with outcome for prostatic adenocarcinomas. *Pathol Res Pract* 2014;210:640-4.
  9. Sarbay BC, Kir G, Topal CS, Gumus E. Significance of the cribriform pattern in prostatic adenocarcinomas. *Pathol Res Pract* 2014;210:554-7.
  10. Mackinnon AC Jr, Luevano A de Araujo LC, et al. Cribriform adenocarcinoma of the lung: clinicopathologic, immunohistochemical, an dmolecular analysis of 15 cases of a distinctive morphologic subtype of lung adenocarcinoma. *Mod Pathol* 2014;27:1063-72.
  11. Lino-Silva LS, Salcedo-Hernández RA, Herrera-Gómez A, et al. Colonic cribriform carcinoma, a morphologic pattern associated with low survival. *Int J Surg Pathol* 2015;23:13-9.
  12. Keefe DT, Schieda N, El Hallani S, et al. Cribriform morphology predicts upstaging after radical prostatectomy in patients with Gleason score 3 + 4 = 7 prostate cancer at transrectal ultrasound (TRUS)-guided needle biopsy. *Virchows Arch* 2015;467:437-42.
  13. Kweldam CF, Kümmerlin IP, Nieboer D, et al. Disease-specific survival of patients with invasive cribriform and intraductal prostate cancer at diagnostic biopsy. *Mod Pathol* 2016;29:630-6.
  14. Lotan TL, Epstein JI. Gleason grading of prostatic adenocarcinoma with glomeruloid features on needle biopsy. *Hum Pathol* 2009;40:471-7.
  15. Magers M, Kunju LP, Wu A. Intraductal carcinoma of the prostate: morphologic features, differential diagnoses, significance, and reporting practices. *Arch Pathol Lab Med* 2015;139:1234-41.
  16. Egevad L, Epstein JI, Hameed O, et al. Ductal adenocarcinoma. In: Moch H, Humphrey PA, Ulbright TM, Reuter VE, eds. WHO Classification of Tumours of the Urinary System and Male Genital Organs. Lyon: IARC; 2016. pp. 166-7.
  17. Guo CC, Epstein JI. Intraductal carcinoma of the prostate on needle biopsy: histologic features and clinical significance. *Mod Pathol* 2006;19:1528-35.
  18. Epstein JI, Oxley J, Ro JY, et al. Intraductal carcinoma. In: Moch H, Humphrey PA, Ulbright TM, Reuter VE, eds. WHO Classification of Tumours of the Urinary System and Male Genital Organs. Lyon: IARC; 2016. pp. 164-5.
  19. Bostwick DG, Qian J. High-grade prostatic intraepithelial neoplasia. *Mod Pathol* 2004;17:360-79.
  20. Bostwick DG, Humphrey PA, Montironi R, Srigley JR. High-grade prostatic intraepithelial neoplasia. In: Moch H, Humphrey PA, Ulbright TM, Reuter VE, eds. WHO Classification of Tumours of the Urinary System and Male Genital Organs. Lyon: IARC; 2016. pp. 162-3.
  21. Lotan TL, Gumuskaya B, Rahimi H, et al. Cytoplasmic pten protein loss distinguishes intraductal carcinoma of the prostate from high grade prostatic intraepithelial neoplasia. *Mod Pathol* 2013;26:587-603.
  22. Liu XY, Jiang YZ, Liu YR, et al. Clinicopathological characteristics and survival outcomes of invasive cribriform carcinoma of breast: a SEERPopulation-Based Study. *Medicine (Baltimore)* 2015;94:e1309.
  23. Cong Y, Qiao G, Zou H, et al. Invasive cribriform carcinoma of the breast: a report of nine cases and a review of the literature. *Oncol Lett* 2015;9:1753-8.
  24. Zhang W, Zhang T, Lin Z, et al. Invasive cribriform carcinoma in a Chinese population: comparison with low-grade invasive ductal carcinoma-not otherwise specified. *Int J Clin Exp Pathol* 2013;6:445-57.
  25. Sapino A, Sneige N, Eusebi V. Adenoid cystic carcinoma. In: Lakhani SR, Ellis LO, Schnitt SJ, Tan PH, van de Vijver MJ, eds. WHO Classification of Tumours of the Breast. Lyon: IARC; 2012. pp. 56-7.
  26. Bussolati G, Badve S. Carcinomas with neuroendocrine features. In: Lakhani SR, Ellis LO, Schnitt SJ, Tan PH, van de Vijver MJ, eds. WHO Classification of Tumours of the Breas. Lyon: IARC; 2012. pp 62-3.
  27. Schnitt SJ, Allred C, Britton P, et al. Ductal carcinoma in situ. In: Lakhani SR, Ellis LO, Schnitt SJ, Tan PH, van de Vijver MJ, eds. WHO Classification of Tumours of the Breast. Lyon: IARC; 2012. Pp. 90-4.
  28. Warth A, Muley T, Kossakowski C, et al. Prognostic impact and clinicopathological correlations of the cribriform pattern in pulmonary adenocarcinoma. *J Thorac Oncol* 2015;10:638-44.
  29. Pelosi G, Fukuoka J, Hiroshima K, Marchevsky AM. Metastases to the lung. In: Travis WD, Brambilla E, Burke AP, Marx A, Nicholson AG, eds. WHO Classification of tumours of the lung, pleura, thymus and Heart. Lyon: IARC; 2015. pp. 148-9.
  30. McLeer-Florin A, Moro-Sibilot D, Melis A, et al. A Dual IHC and FISH testing for ALK gene rearrangement in lung adenocarcinomas in a routine practice: a French study. *J Thorac Oncol* 2012;7:348-54.
  31. LiVolsi VA, Albores-Saavedra J, Asa SL, et al. Papillary carcinoma. In: DeLellis RA, Lloyd RV, Heitz PU, Eng C, eds. World Health Organization Classification of Tumours. Pathology and Genetics of Tumours of Endocrine Organs. Lyon: IARC; 2004. pp 57-66.
  32. Cameselle-Teijeiro J, Menasce LP, Yap BK, et al. Cribriform-morular variant of papillary thyroid carcinoma: molecular characterization of a case with neuroendocrine differentiation and aggressive behavior. *Am J Clin Pathol* 2009;131:134-42.
  33. Chikkamuniyappa S, Jagirdar J. Cribriform-morular variant of papillary carcinoma: association with familial adenomatous polyposis - report of three cases and review of literature. *Int J Med Sci* 2004;1:43-9.
  34. Cameselle-Teijeiro J, Ruiz-Ponte C, Loidi L, et al. Somatic but not germline mutation of the APC gene in a case of cribriform-morular variant of papillary thyroid carcinoma. *Am J Clin Pathol* 2001;115:486-93.
  35. Nikiel B, Chekan M, Jarzab M, Lange D. Endogenous avidin biotin activity (EABA) in thyroid pathology: immunohistochemical study. *Thyroid Res* 2009;2:5.
  36. Subramaniam MM, Putti TC, Anuar D, et al. Clonal characterization of sporadic cribriform-morular variant of papillary thyroid carcinoma by lasermicrodissection-based APC mutation analysis. *Am J Clin Pathol* 2007;128: 994-1001.
  37. Lauwers GY, Carneiro F, Graham DY, et al. Gastric carcinoma. In: Bosman FT, Carneiro F, Hruban RH, Theise ND, eds. WHO Classification of Tumours of the Digestive System. Lyon: IARC; 2010. Pp. 52-4.
  38. Kim JH, Bae JM, Oh HJ, et al. Pathologic factors associated with prognosis after adjuvant chemotherapy in stage ii/iii

- microsatellite-unstable colorectal cancers. *J Pathol Transl Med* 2015;49:118-28.
39. Arps DP, Chan MP, Patel RM, Andea AA. Primary cutaneous cribriform carcinoma: report of six cases with clinicopathologic data and immunohistochemical profile. *J Cutan Pathol* 2015;42:379-87.
40. Cacchi C, Persechino S, Fianza L, Bartolazzi A. A primary cutaneous adenoid-cystic carcinoma in a young woman. Differential diagnosis and clinical implications. *Rare Tumors* 2011;3:e3.
41. Requena L, Kutzner H, Hurt MA, et al. Malignant tumours with apocrine and eccrine differentiation. In: LeBoit PE, Burg G, Weedon D, Sarasain A, eds. *World Health Organization Classification of Tumours. Pathology and Genetics of Skin Tumours*. Lyon: IARC; 2006. pp 134-35.

Non-commercial use only